



**Graf 1.** Algoritmus liečby hematurie po transplantácii obličky

**Graf 1.** Algorithm of hematuria treatment after kidney transplantation



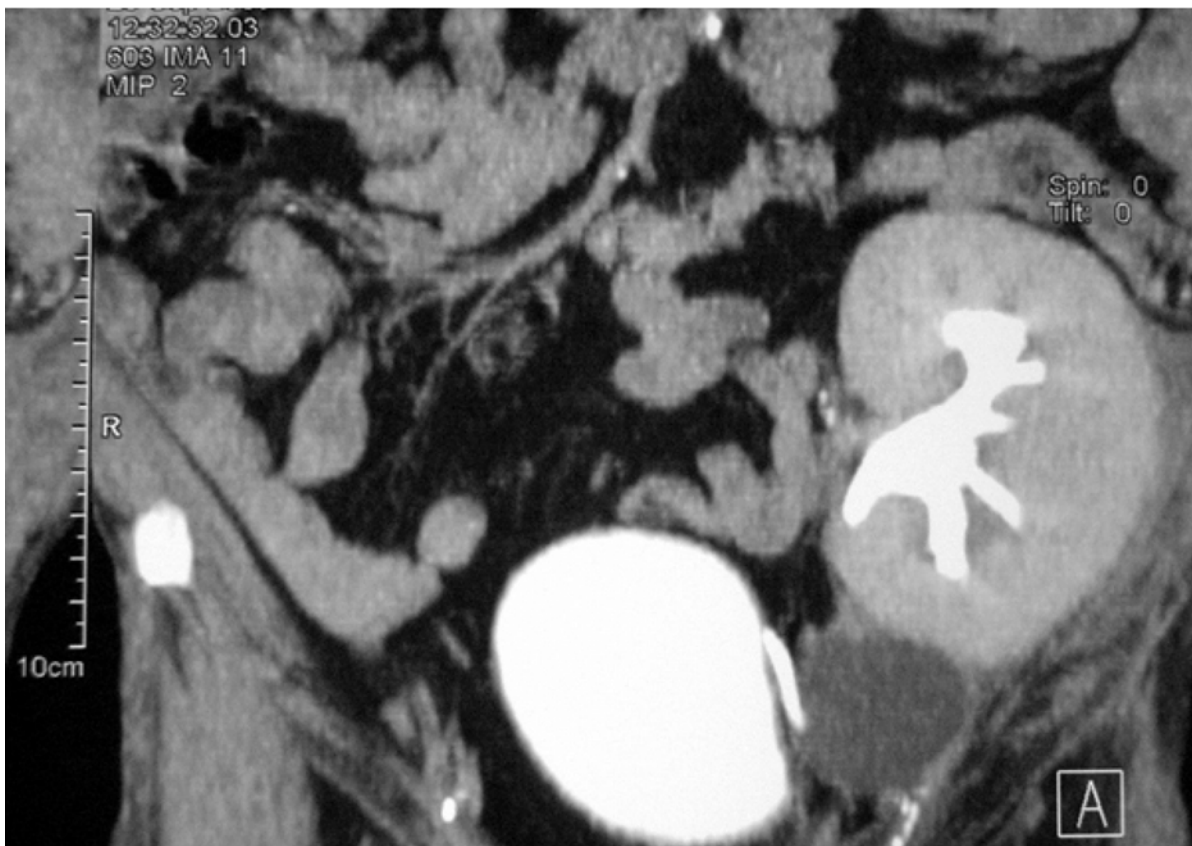

**Obr. 2.** Malá lymfocele pri dolnom póle transplantovanej obličky

**Fig. 2.** A small lymphocele under the lower pole of the transplanted kidney